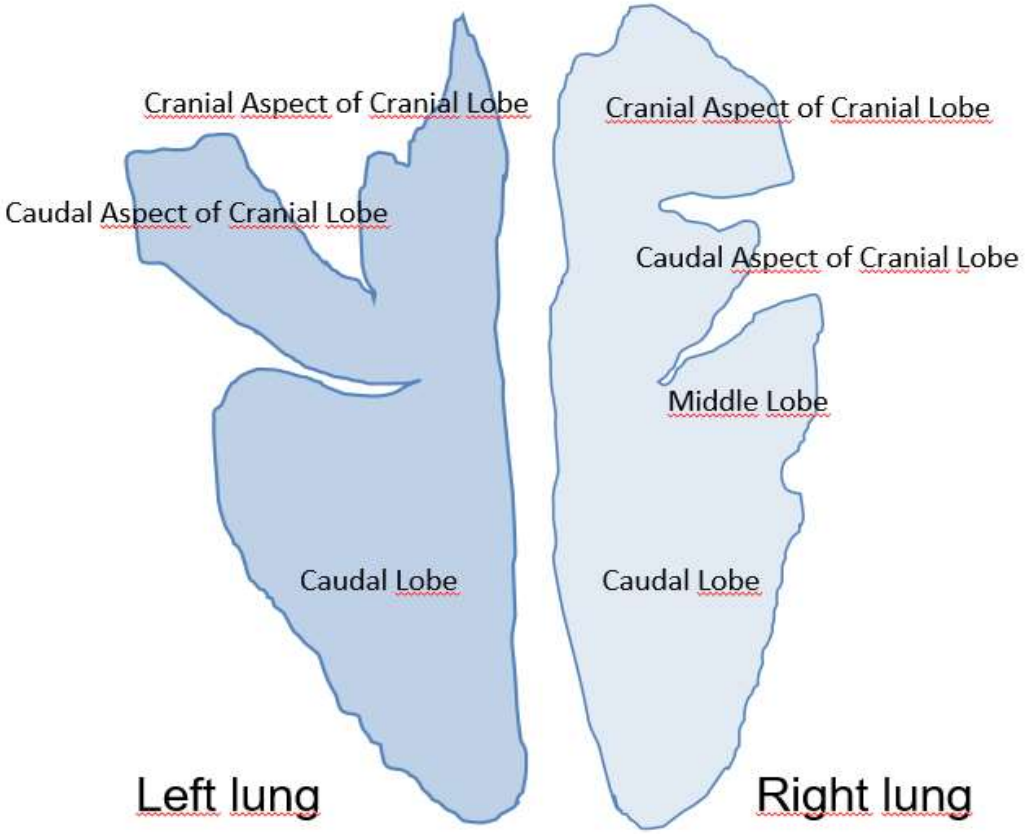
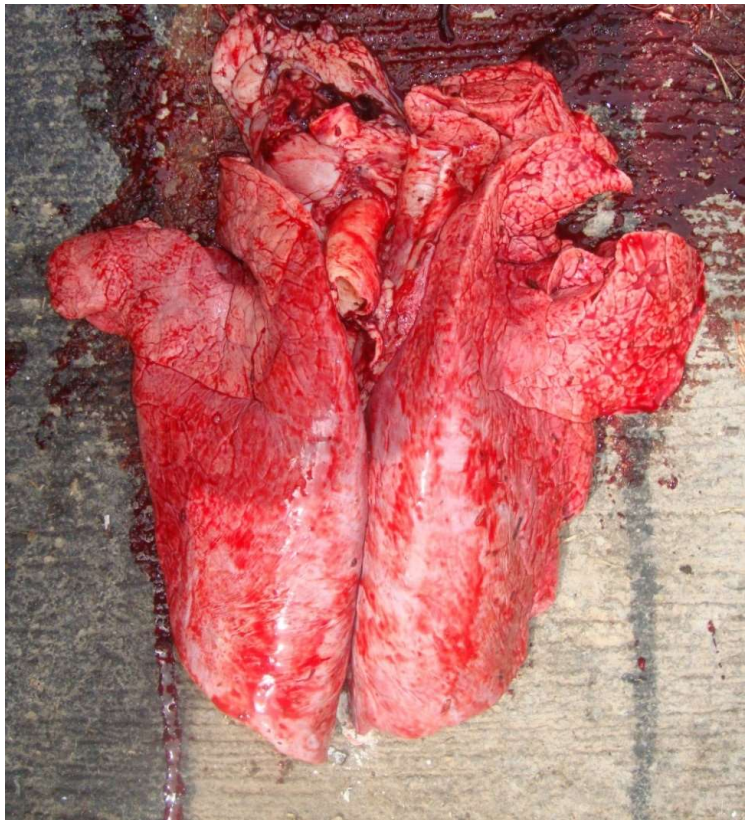
ANATOMÍA DEL PULMÓN



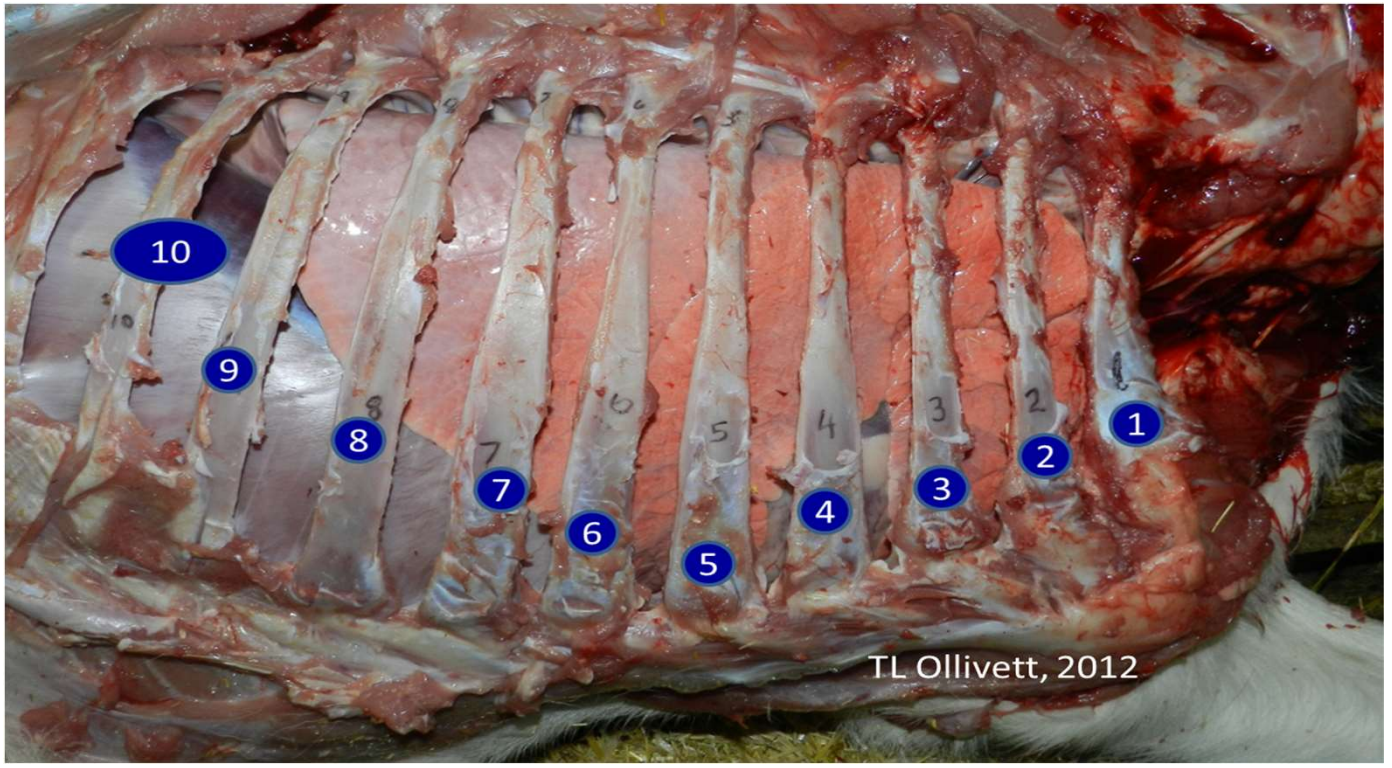


PUNTOS DE REFERENCIA ECOGRÁFICA

Landmarks for the right lung during ultrasonographic examination				
	Lung Lobe			
	Caudal	Middle	Caudal Aspect of Cranial Lobe	Cranial Aspect of Cranial Lobe
R-ICS	10 to 6	5	4 to 3	2 to 1
Ventral Landmarks	Diaphragm	CCJ and pleural deviation	Heart	Internal thoracic arteria and vein

Landmarks for the left lung during ultrasonographic examination			
	Lung Lobe		
	Caudal	Caudal Aspect of Cranial Lobe	Cranial Aspect of Cranial Lobe
R-ICS	10 to 6	5 to 4	3 to 2
Ventral Landmarks	Diaphragm	CCJ and pleural deviation	Heart

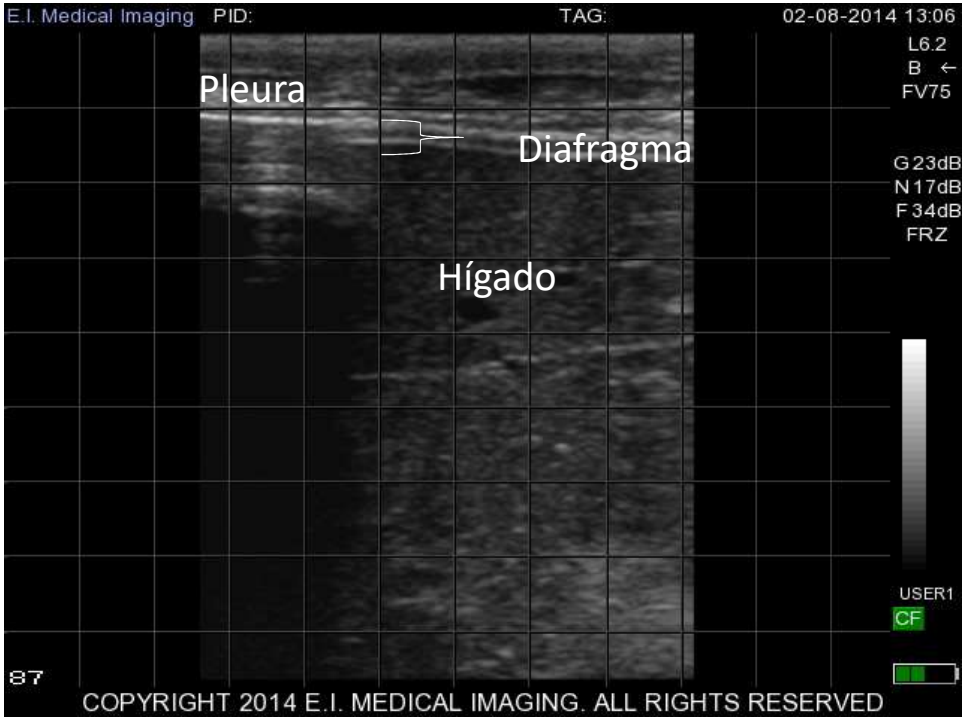
EXAMEN TORÁCICO PULMÓN DERECHO



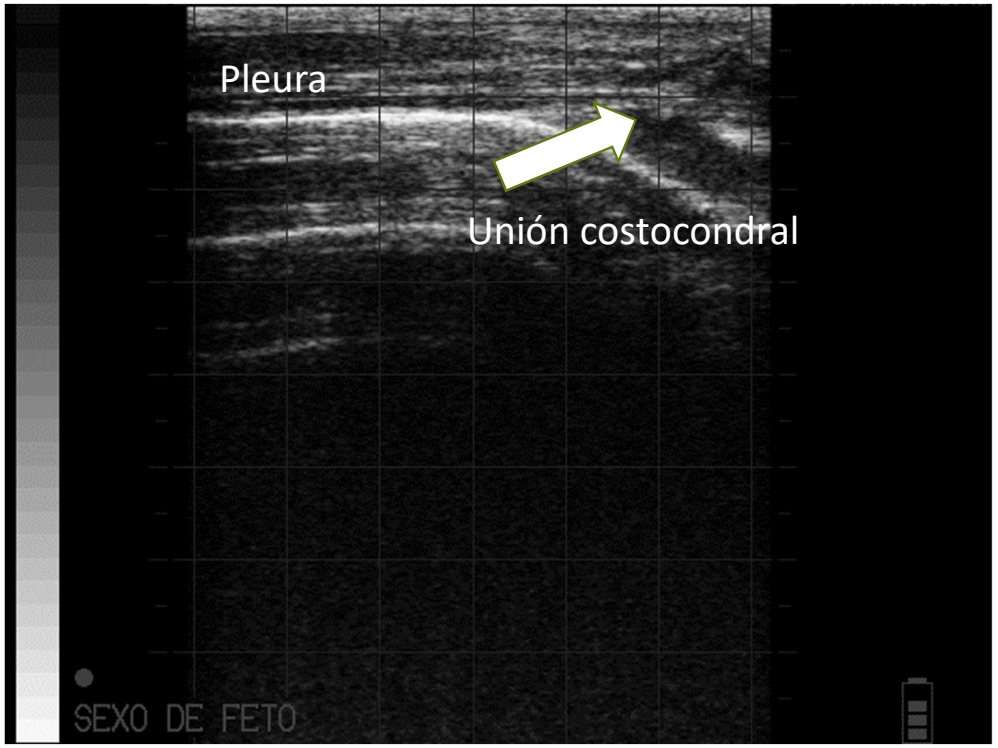
EXAMEN TORÁCICO PULMÓN IZQUIERDO



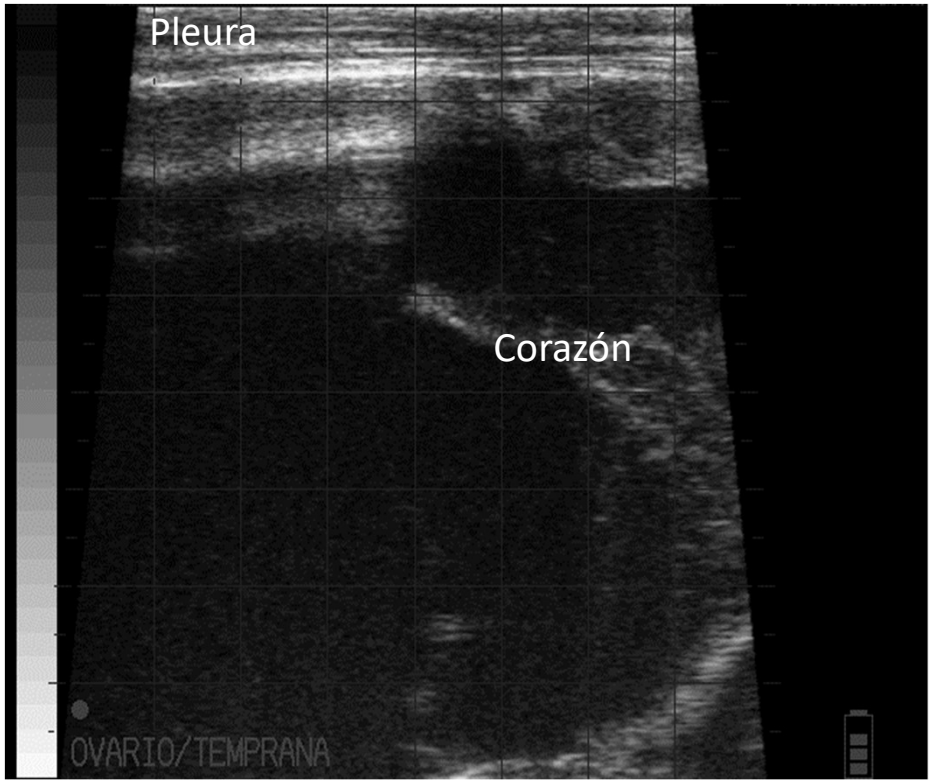
LÓBULO CAUDAL DERECHO (6-10º ICS)



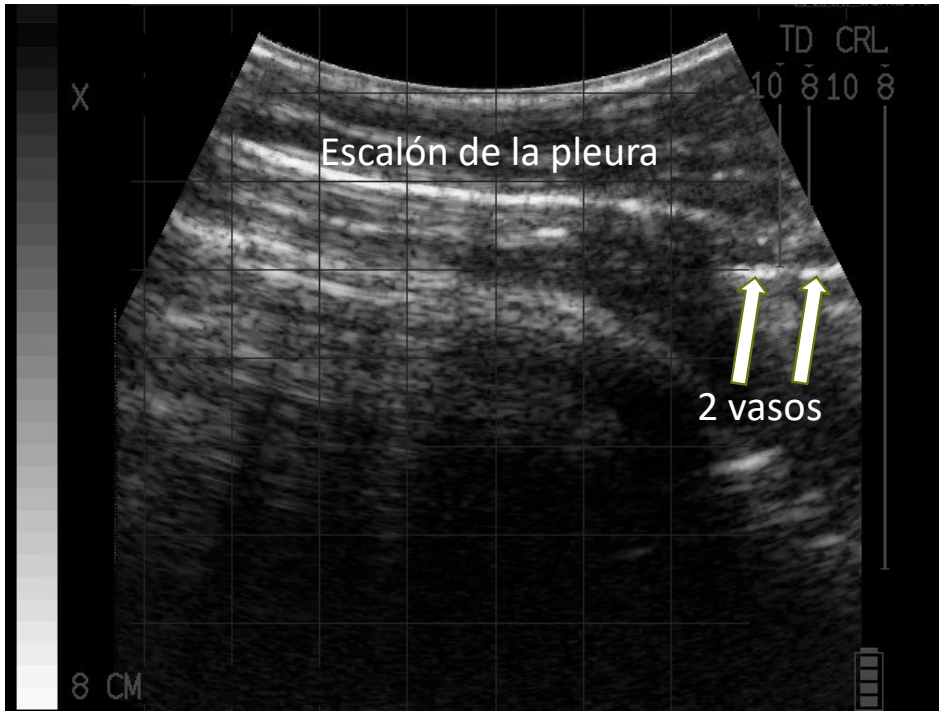
LÓBULO MEDIO DERECHO (5º ICS)



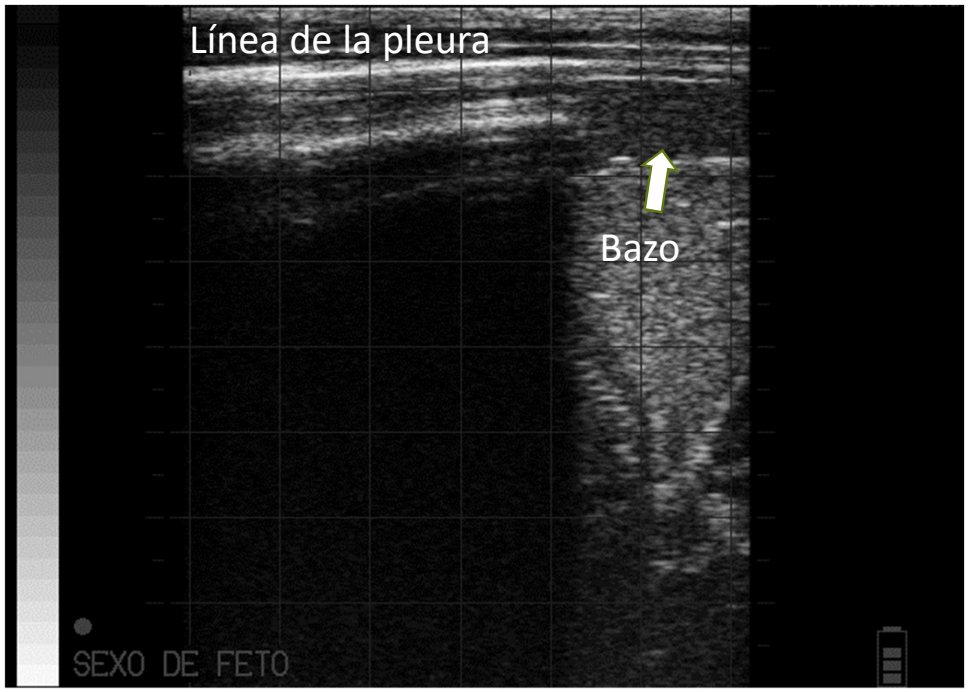
PARTE CAUDAL DEL LÓBULO CRANEAL DERECHO (3º-4º ICS)



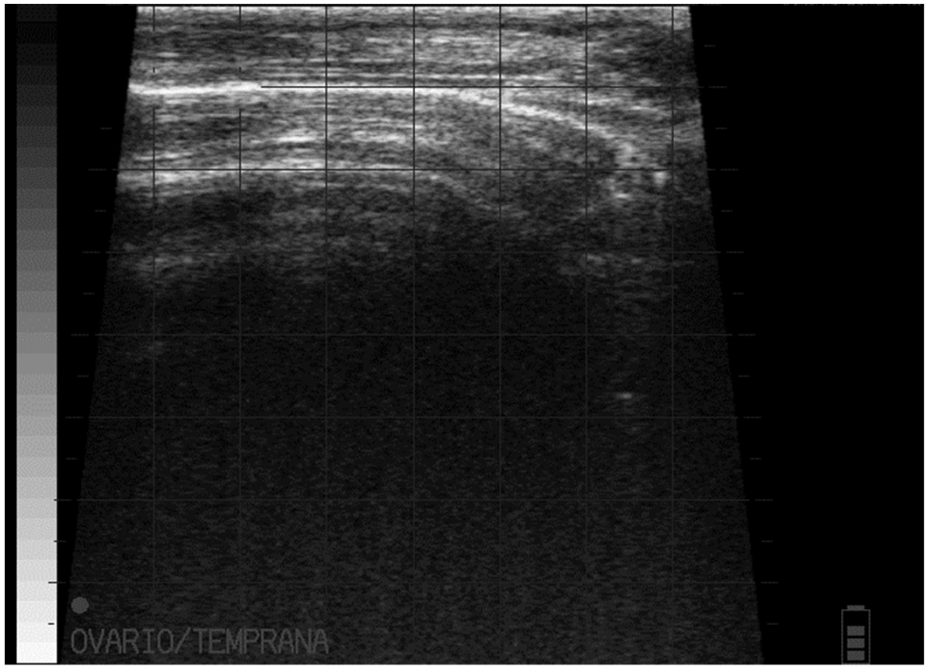
PARTE CRANEAL DEL LÓBULO CRANEAL DERECHO (1º-2º ICS)



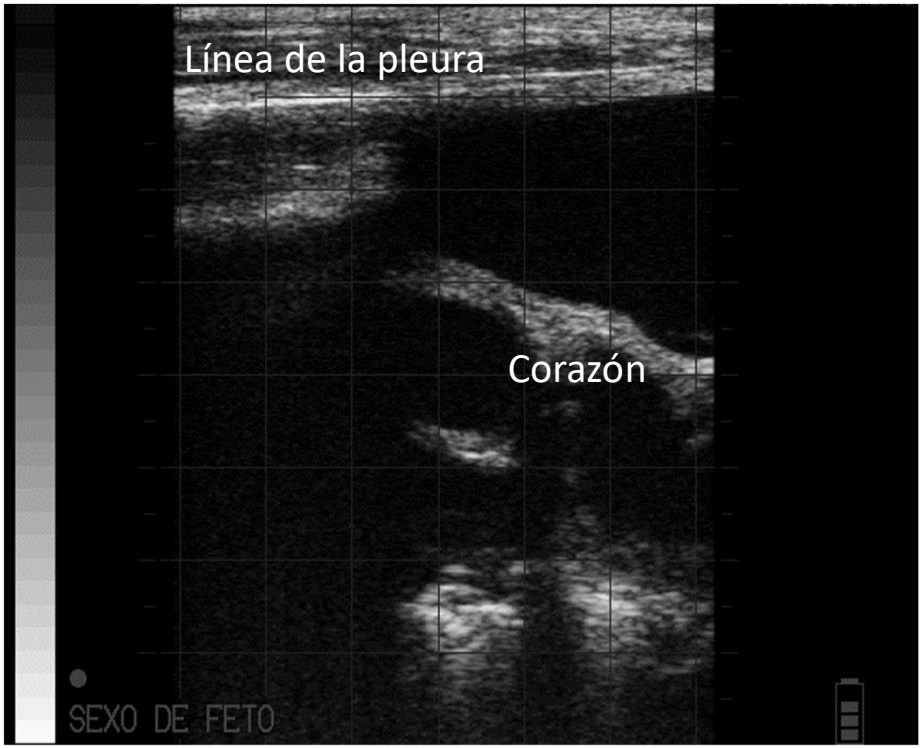
LOBULO CAUDAL IZQUIERDO (8º-6º ICS)



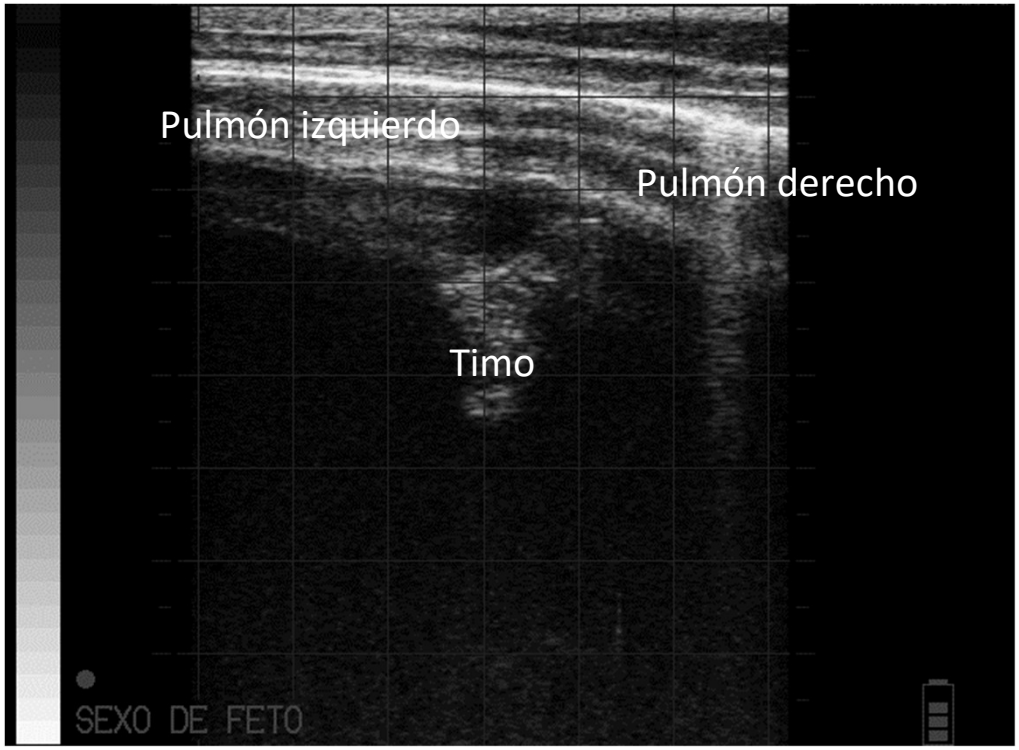
PARTE CAUDAL DEL LÓBULO CRANEAL IZQUIERDO (4º-5º ICS)



PARTE CRANEAL DEL LÓBULO CRANEAL IZQUIERDO (3º-2º ICS)



PARTE CRANEAL DEL LÓBULO CRANEAL (2º-1º ICS)

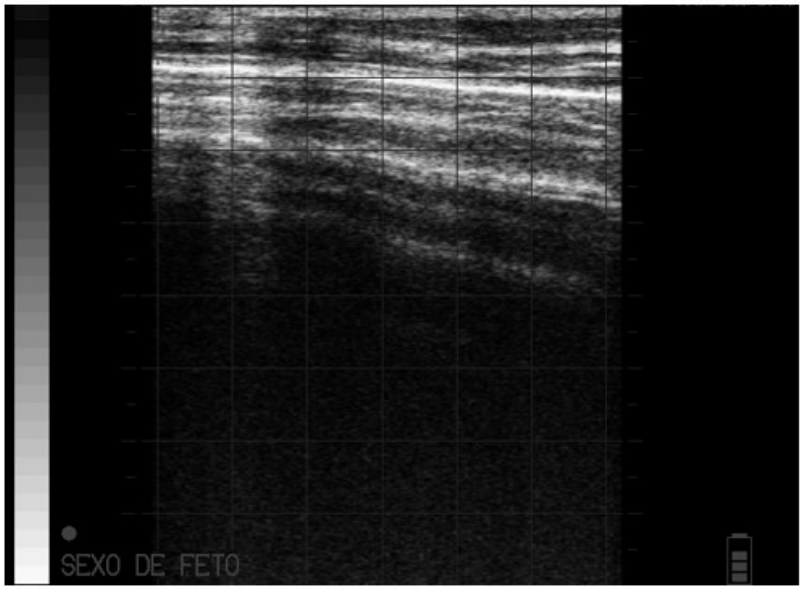


CHECHEAR LA ORIENTACIÓN

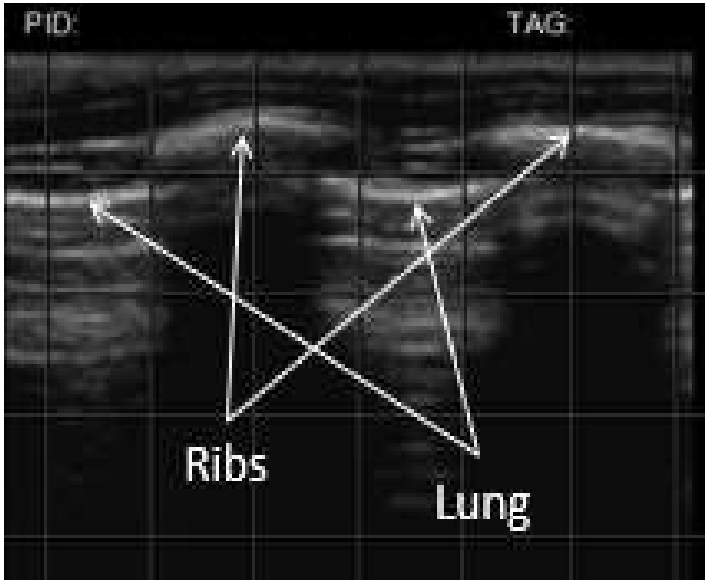
Superficial

Dorsal

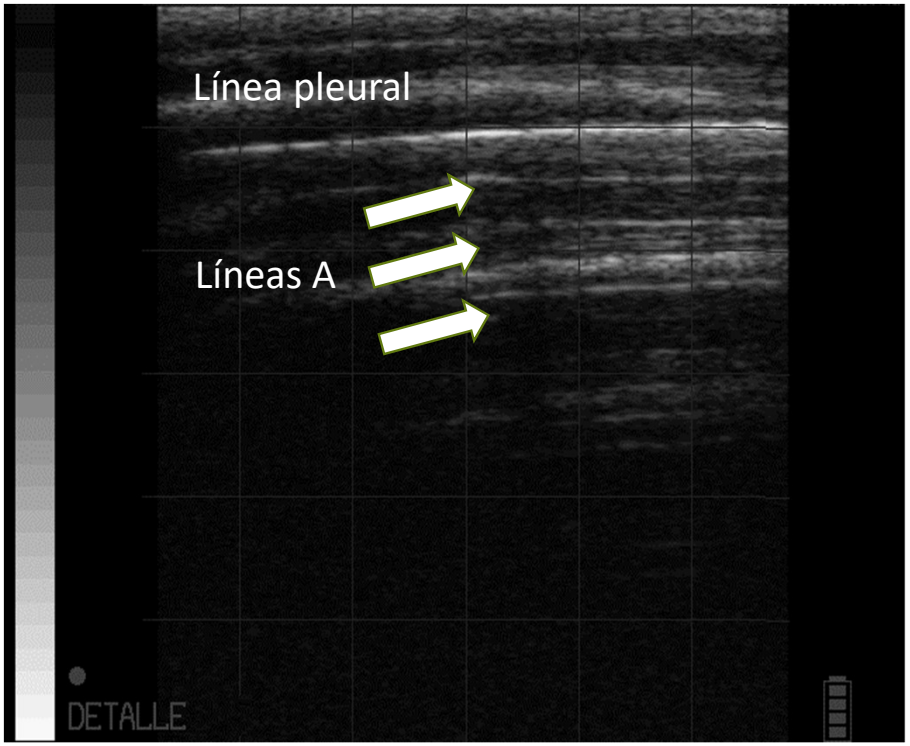
Deep



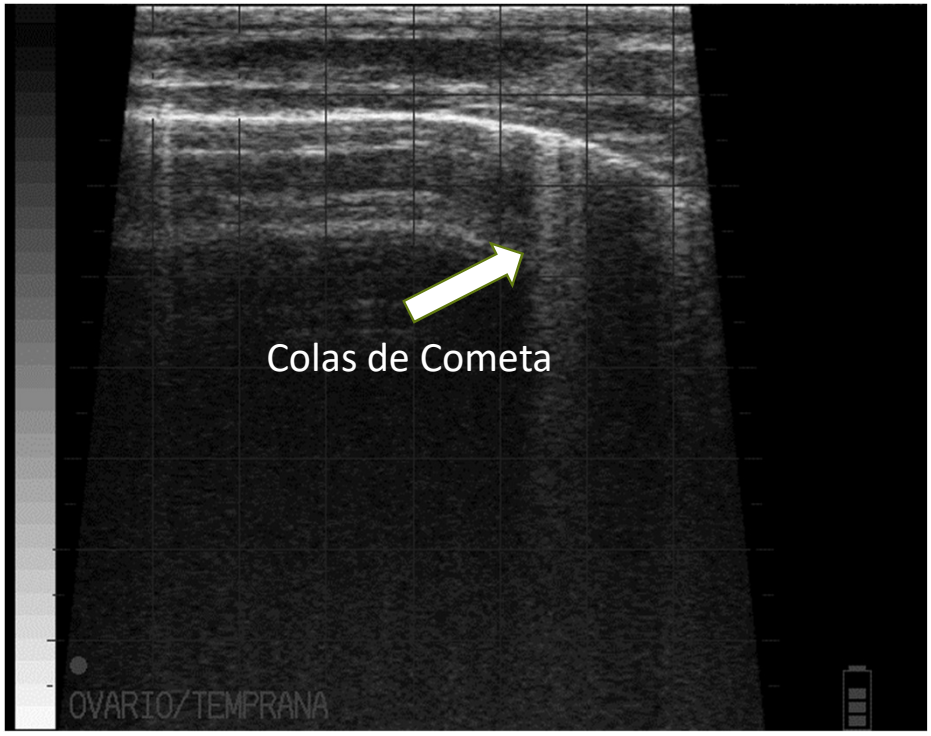
Ventral



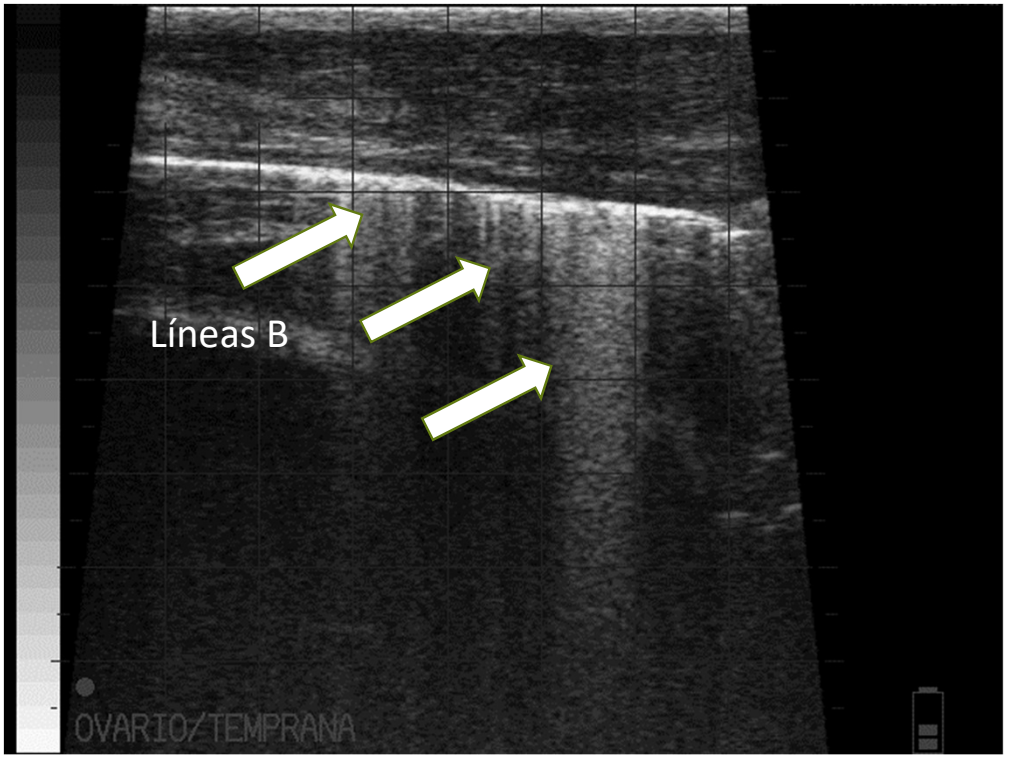
PULMÓN SANO



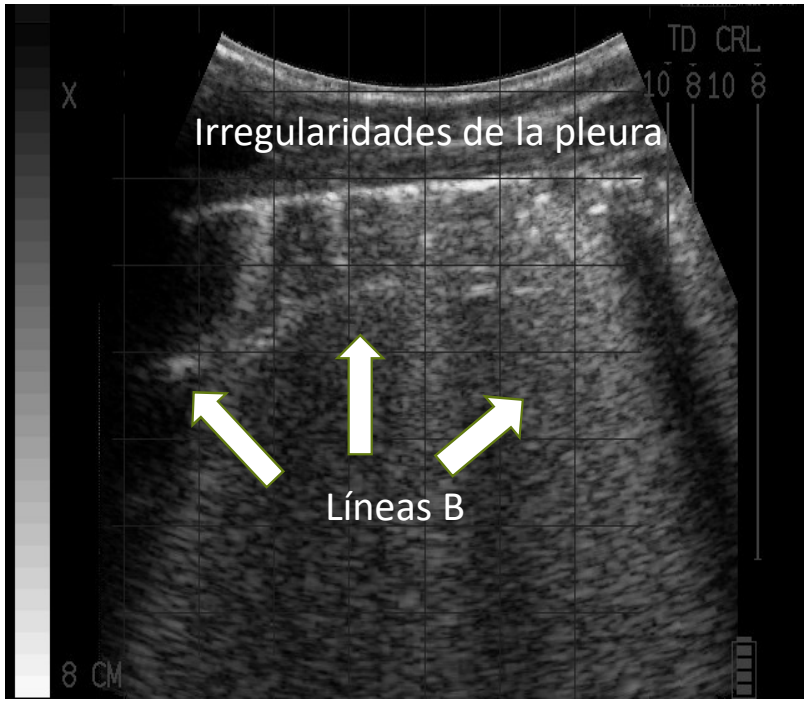
PULMÓN SANO

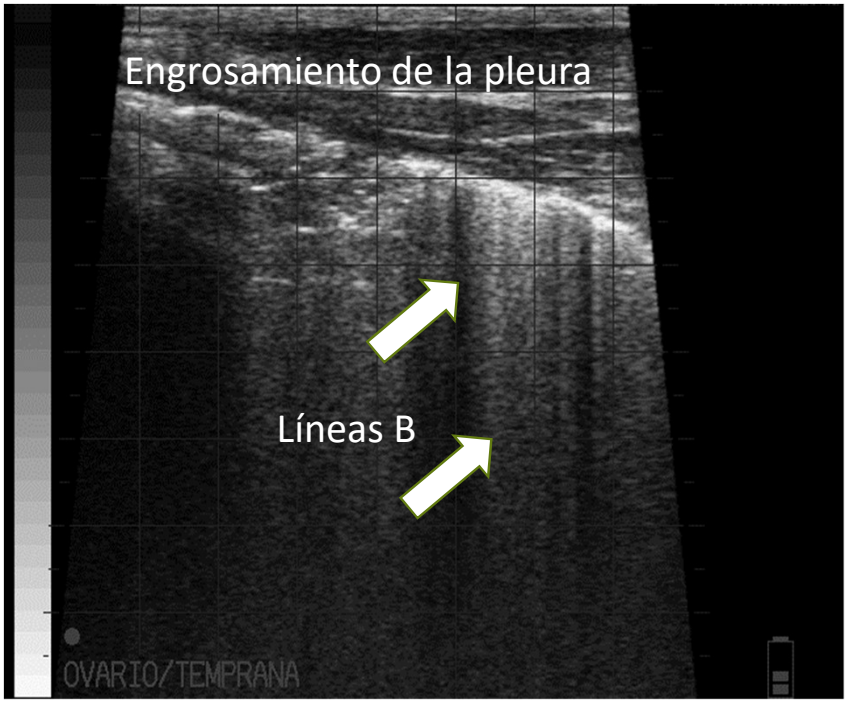


PULMÓN SANO

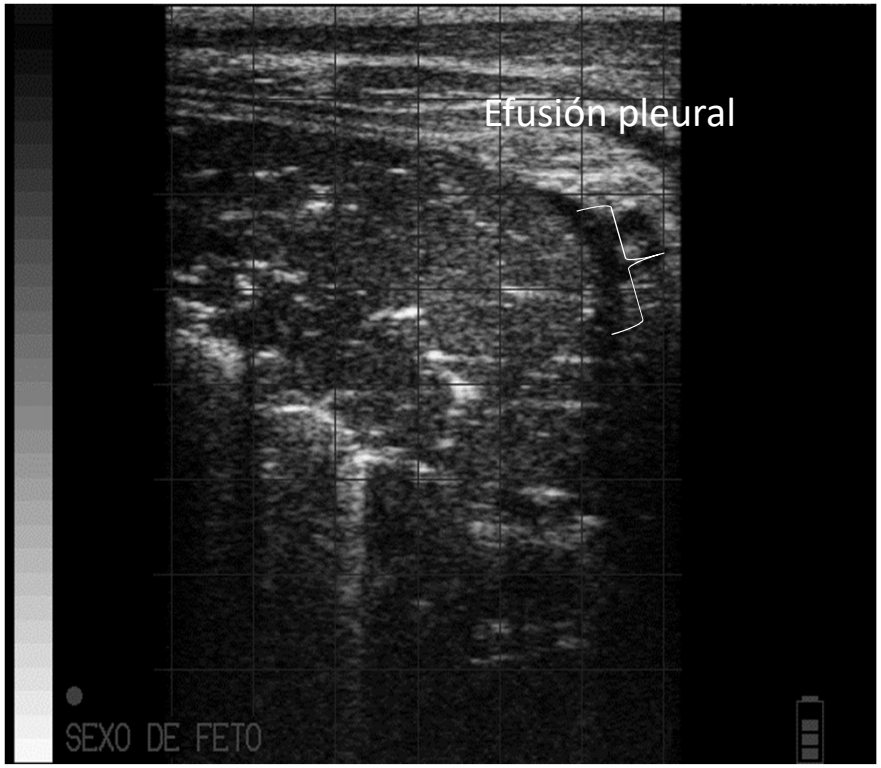


IRREGULARIDADES DE LA PLEURA Y AUMENTO DE ESPESOR



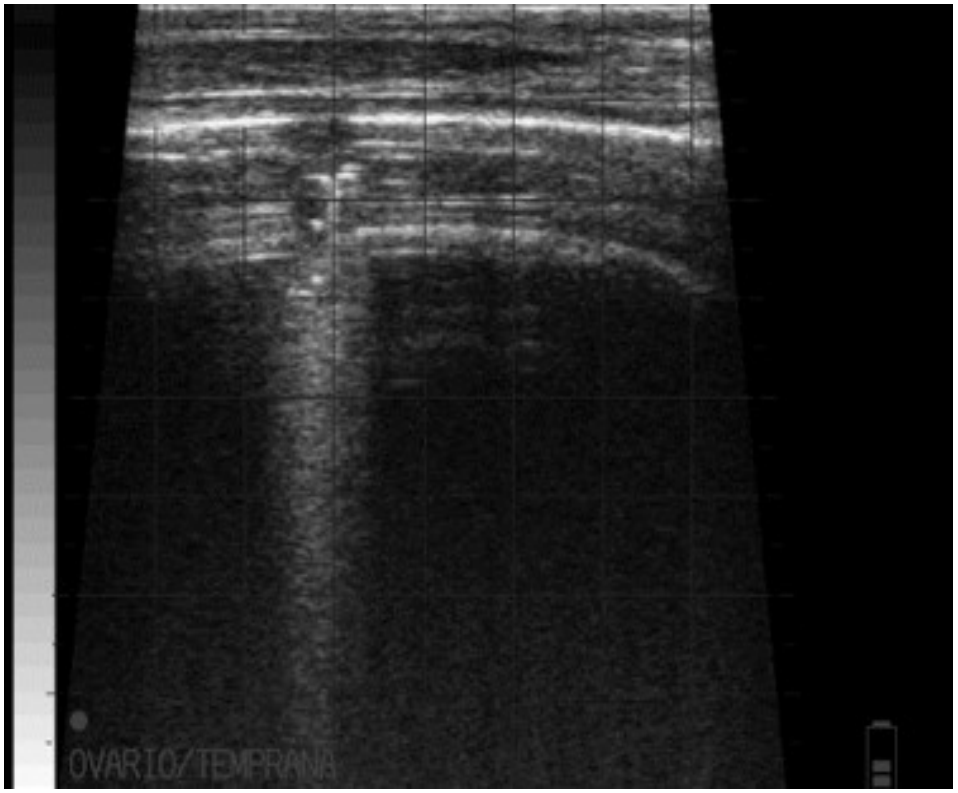


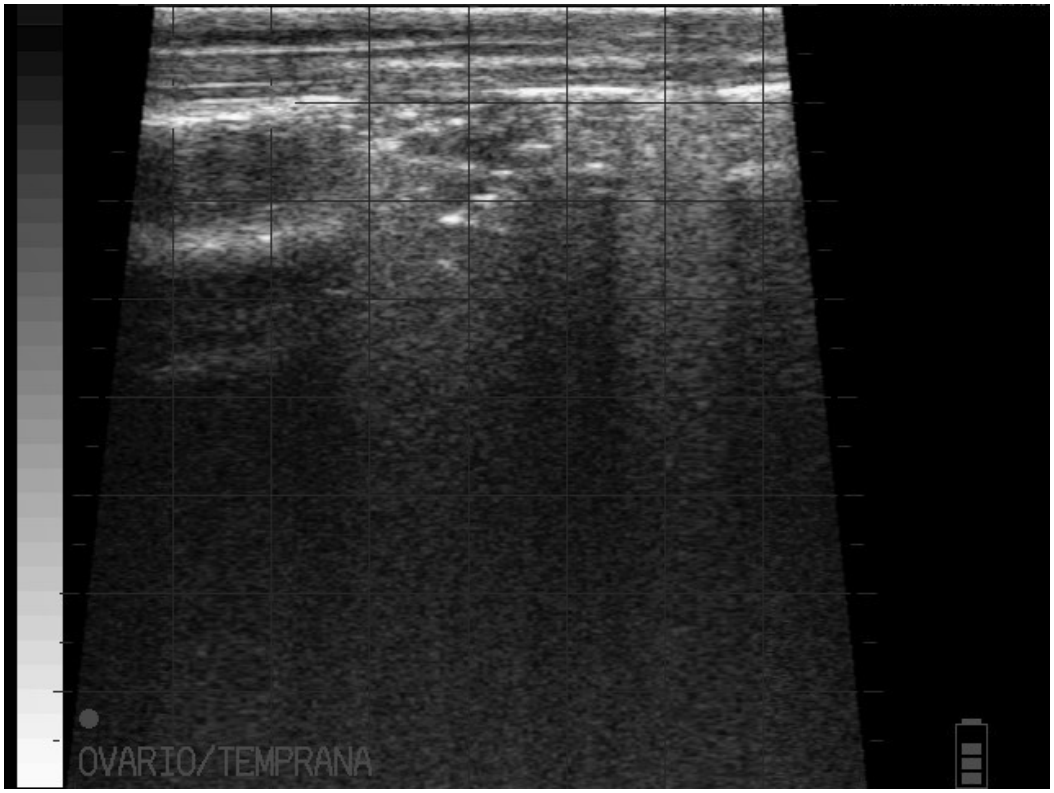
EFUSIÓN PLEURAL



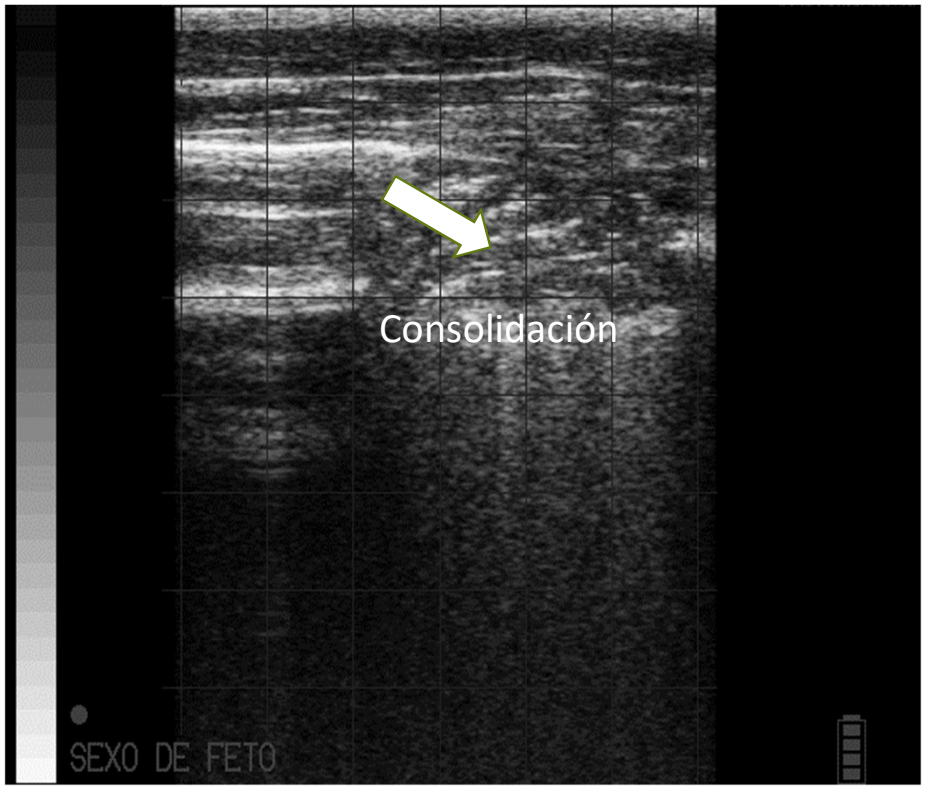


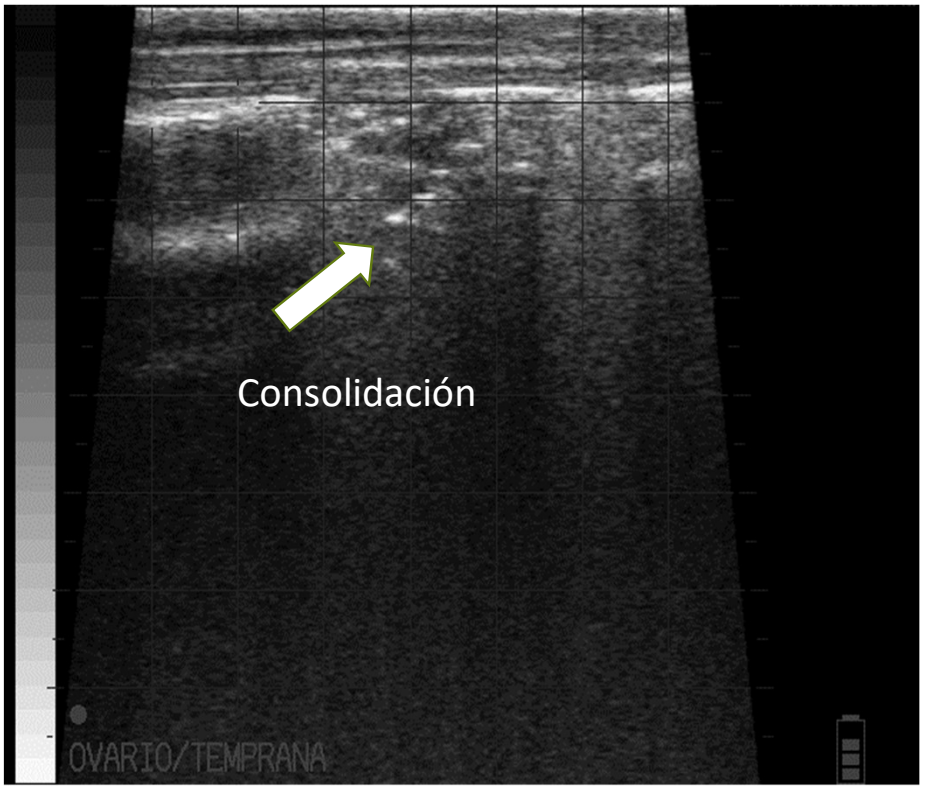
LESIONES LOBULARES



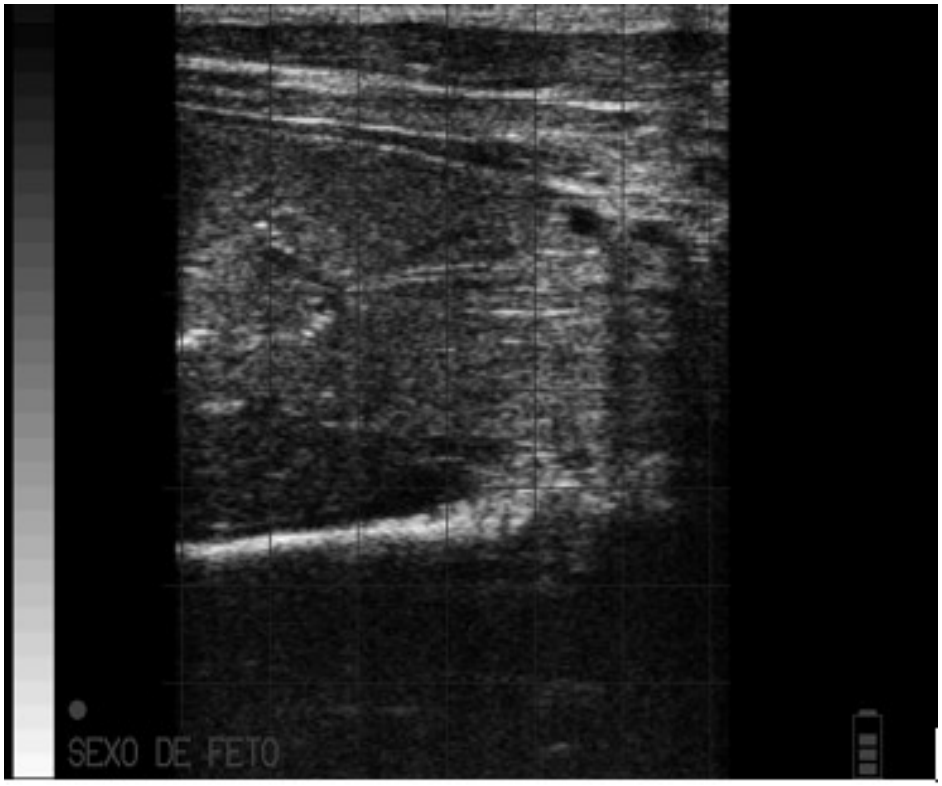


LESIONES LOBULARES



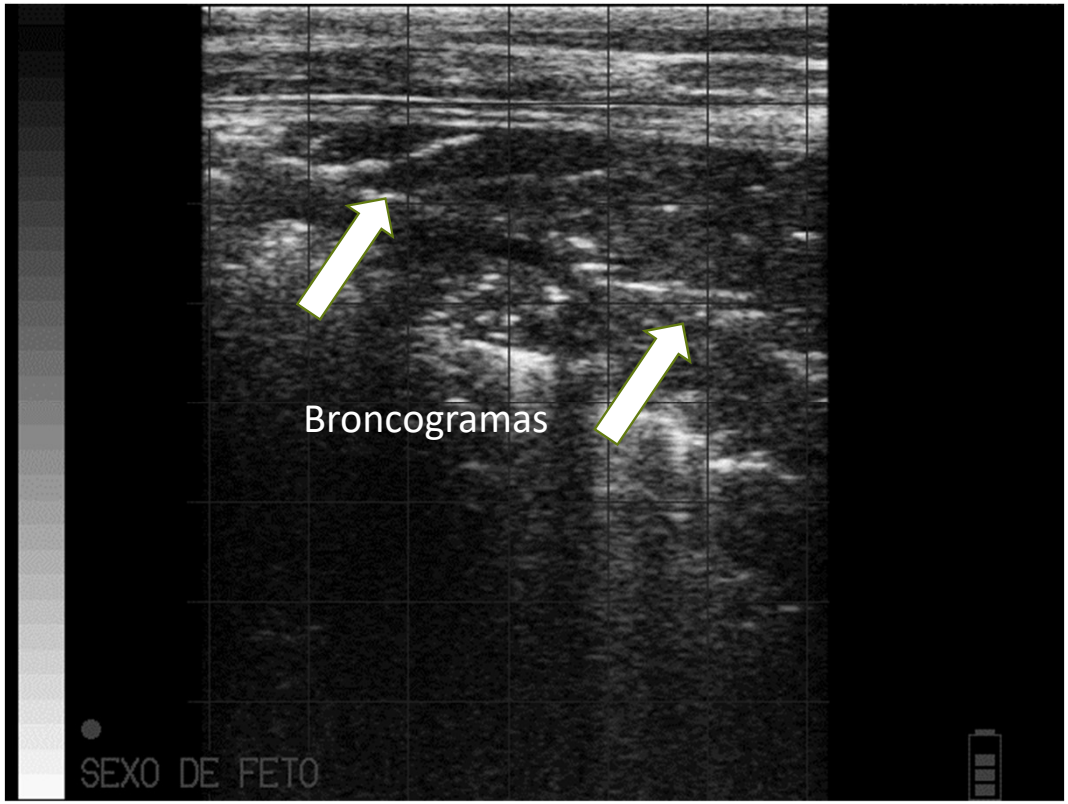


LESIONES LOBULARES

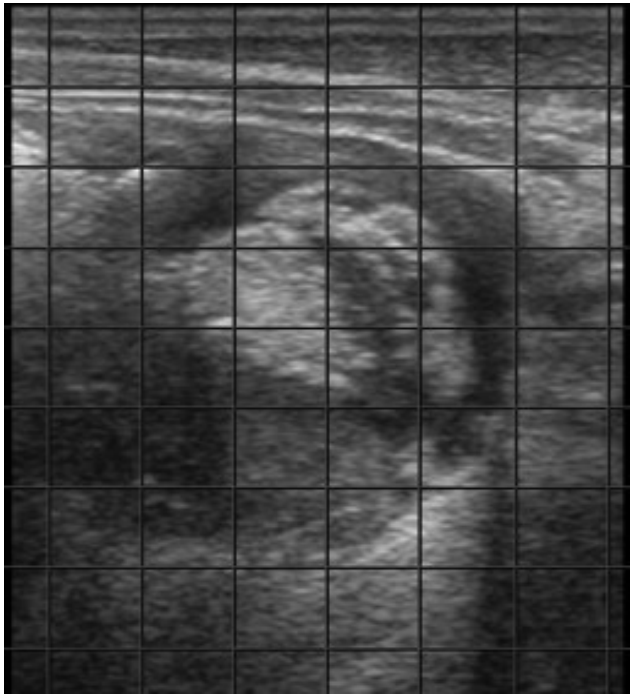


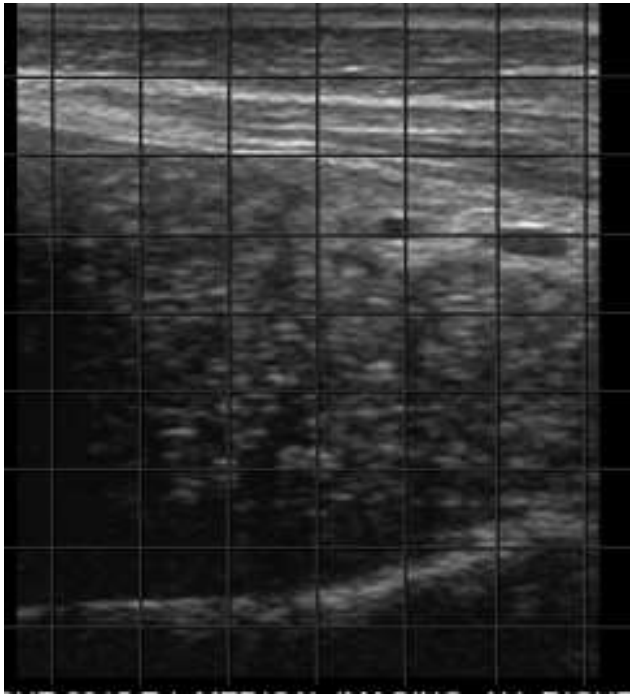


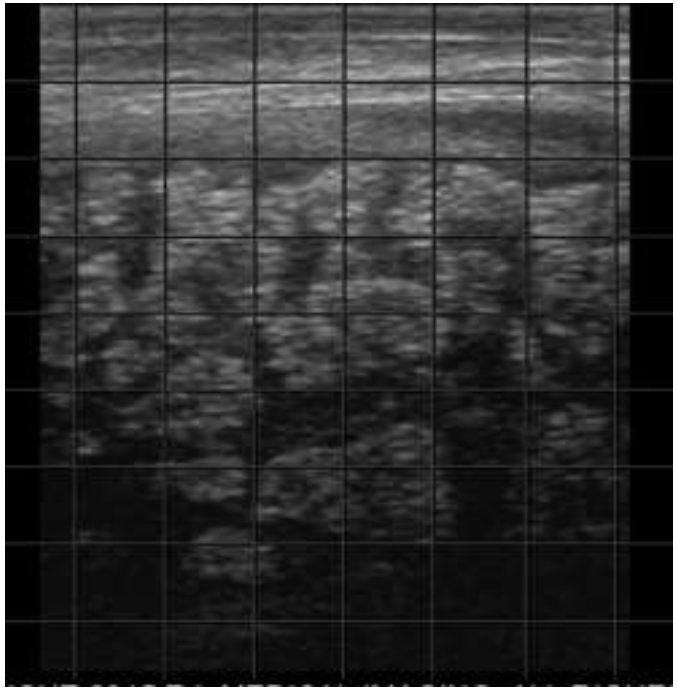
LESIONES LOBARES



ABSCESOS PULMONARES



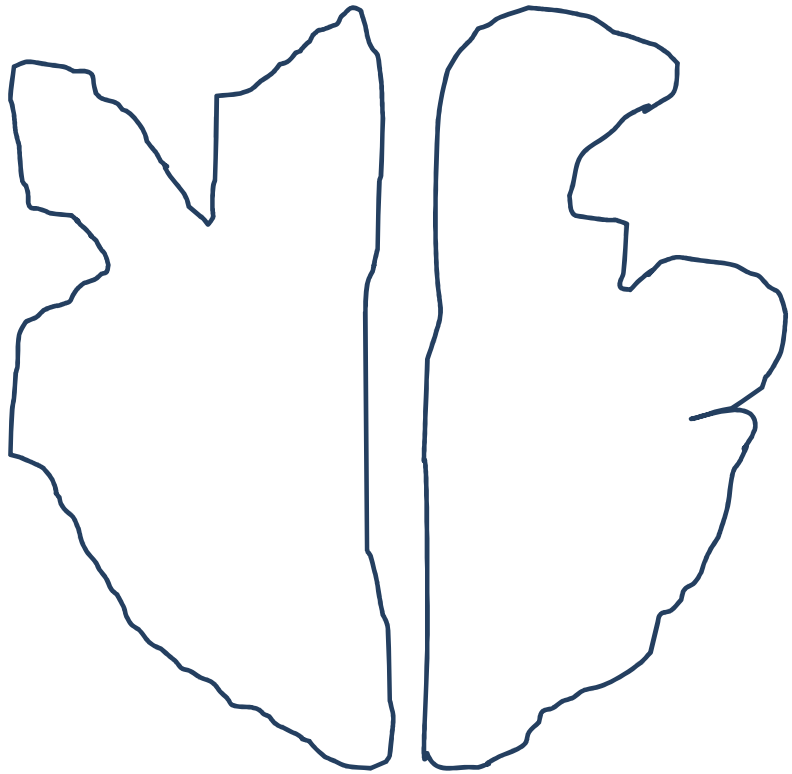




PUNTUACIÓN ECOGRAFÍA PULMONAR

Score 0-5. Ollivet

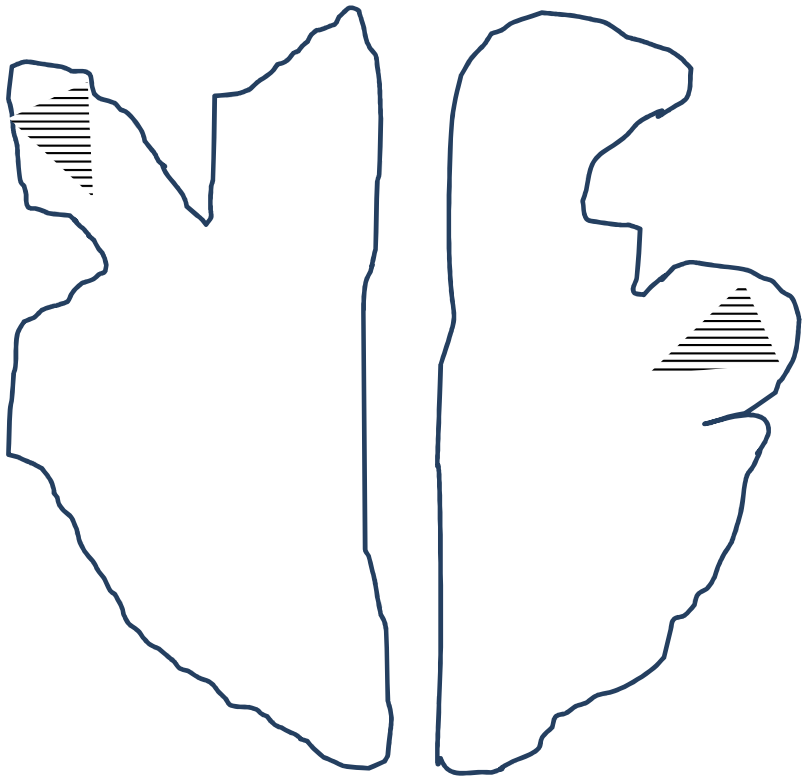
0. Pulmón aireado sin colas de cometa



PUNTUACIÓN ECOGRAFÍA PULMONAR

Score 0-5

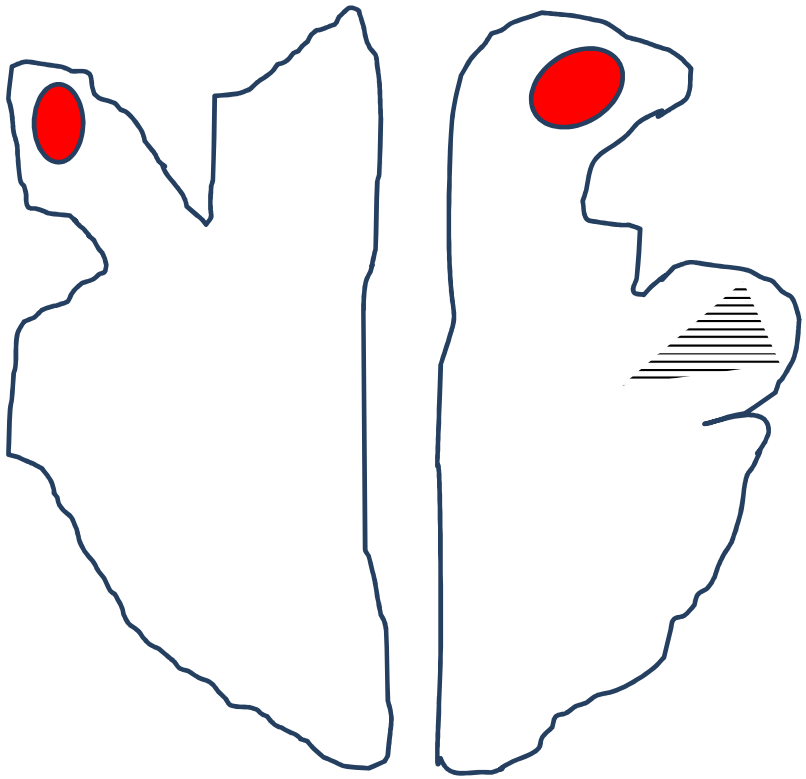
1. Pulmón aireado con colas de cometa



PUNTUACIÓN ECOGRAFÍA PULMONAR

Score 0-5

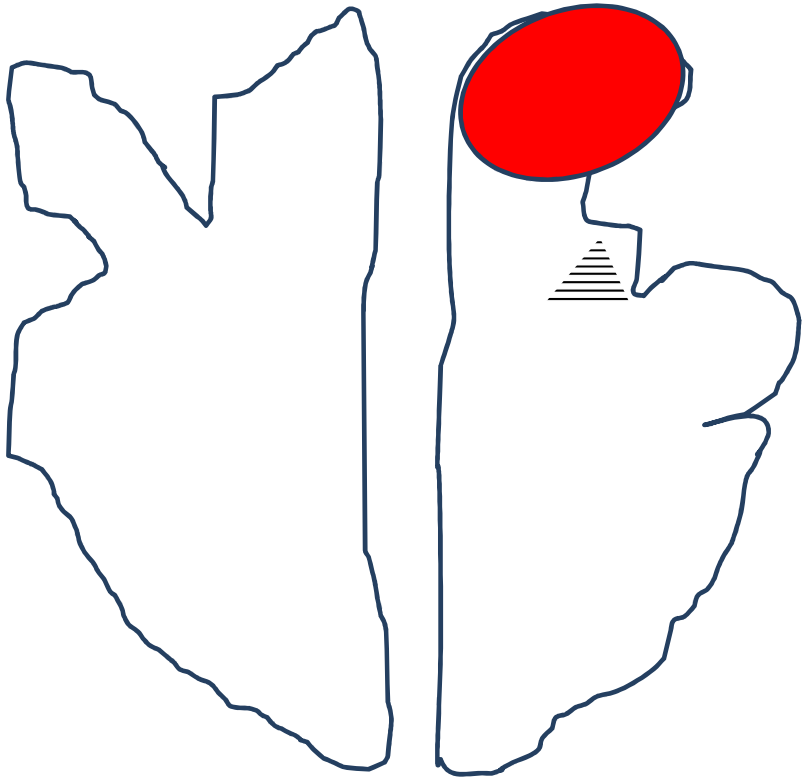
2. Neumonía lobular, pequeñas lesiones ≥3 cm



PUNTUACIÓN ECOGRAFÍA PULMONAR

Score 0-5

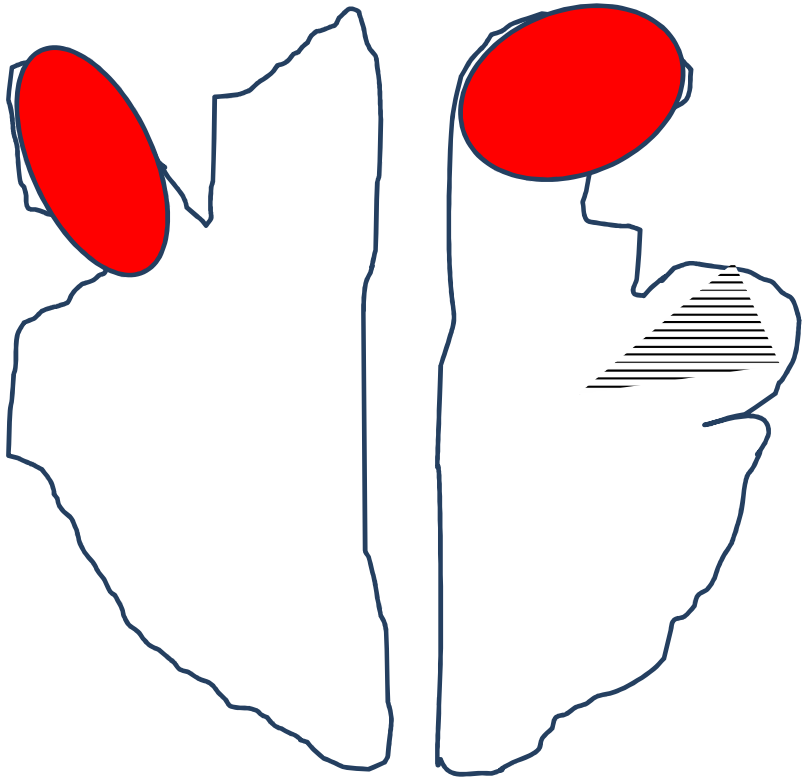
3. Neumonía lobar un solo lóbulo afectado



PUNTUACIÓN ECOGRAFÍA PULMONAR

Score 0-5

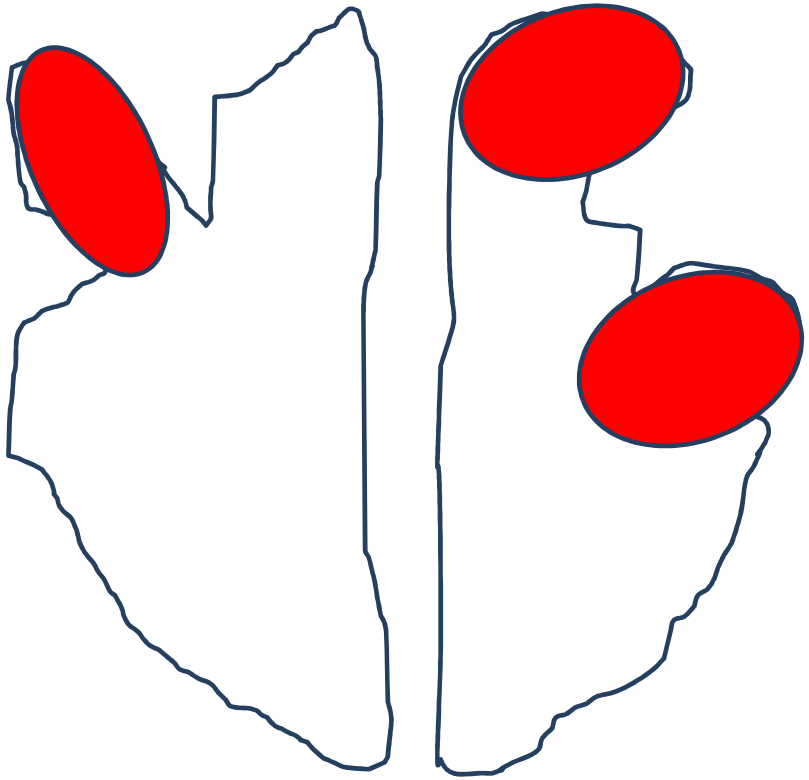
4. Neumonía lobar con 2 lóbulos afectados



PUNTUACIÓN ECOGRAFÍA PULMONAR

Score 0-5

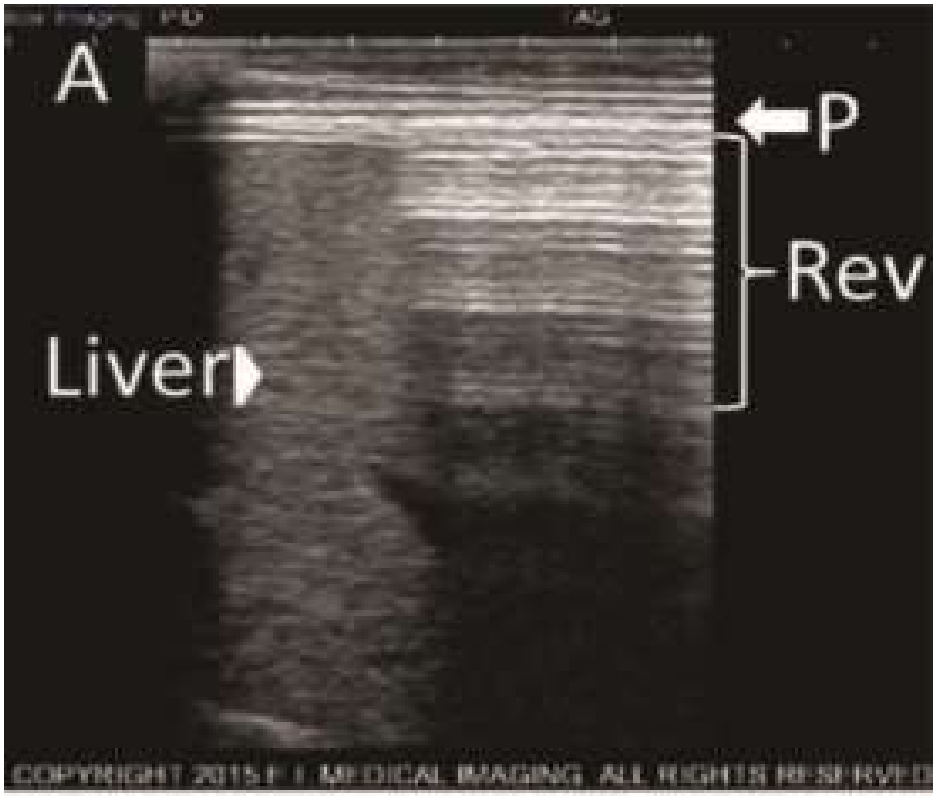
5. Neumonía lobar con 3 o más lóbulos afectados



PUNTUACIÓN ECOGRAFÍA PULMONAR

Score 1- 4. Buczinski

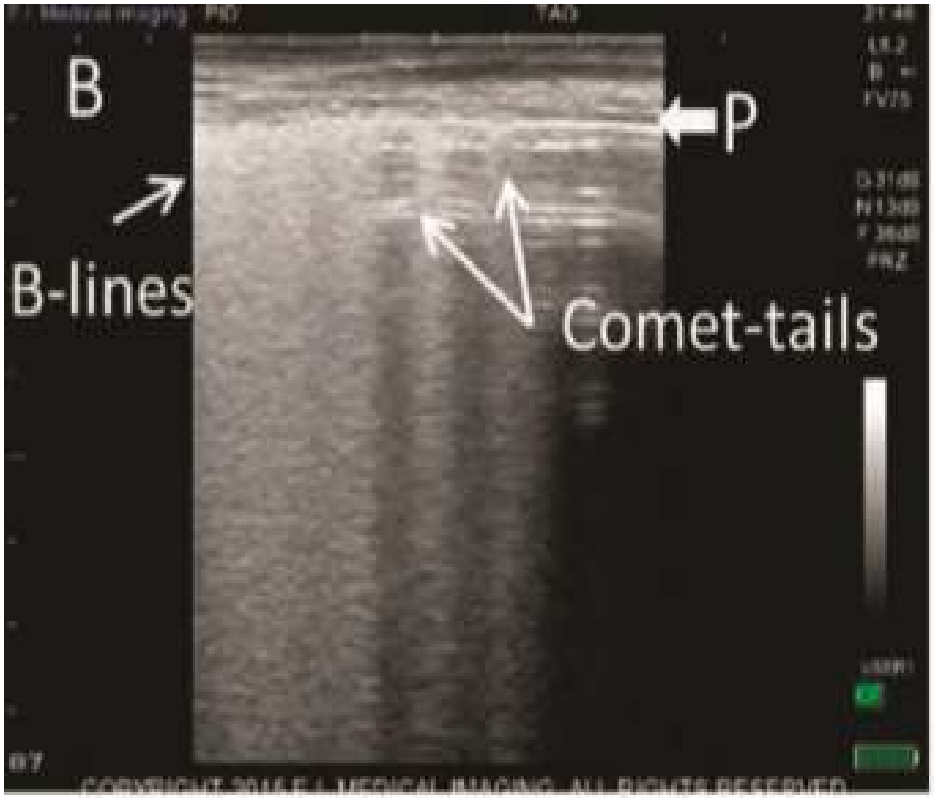
1. Pulmón sin anormalidades



PUNTUACIÓN ECOGRAFÍA PULMONAR

Score 1- 4

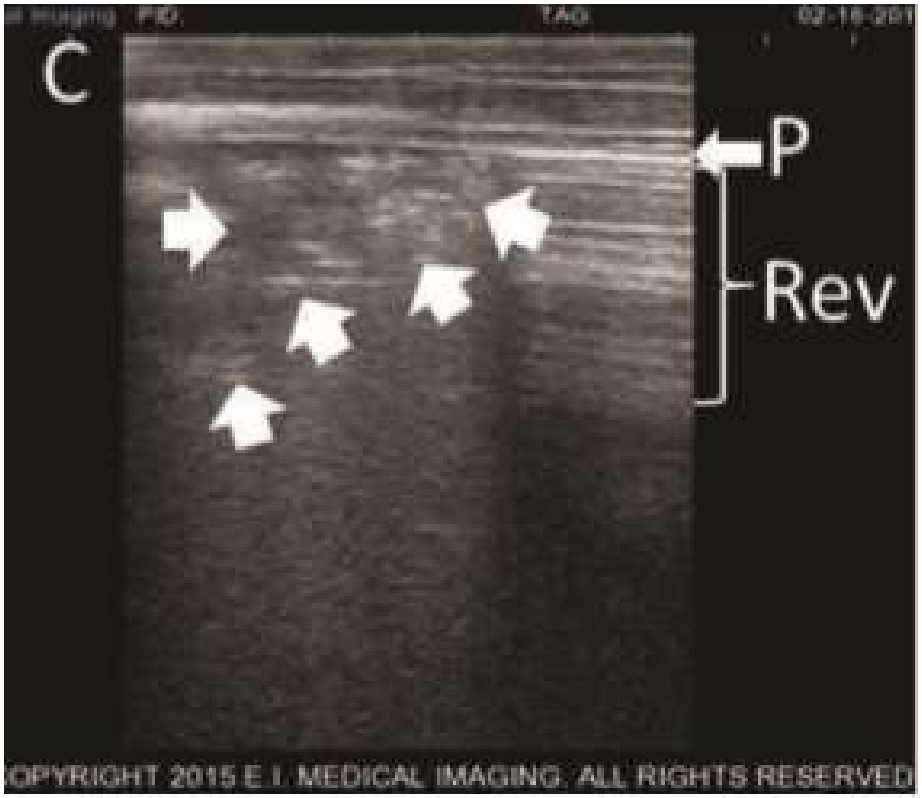
2. Múltiples colas de cometa o líneas B



PUNTUACIÓN ECOGRAFÍA PULMONAR

Score 1- 4

3. ≥ 3- 6 cm de profundidad



PUNTUACIÓN ECOGRAFÍA PULMONAR

Score 1- 4

4. > 6 cm de profundidad, presencia de absceso o efusión pleural > 1 cm

